



Occluded SFA Stent Treated with iCHOR Vascular's Endovascular Fogarty System
Palm Vascular (OBL) - Coral Gables, FL

Blood Loss
<5mL

of Passes
2

Device Time*
<25 minutes

*"Works well in our OBL practice for thrombosed arterial stents
as well as embolic material above and below the knee"*

Dr. Robert E. Beasley, Palm Vascular.



Pre Angio



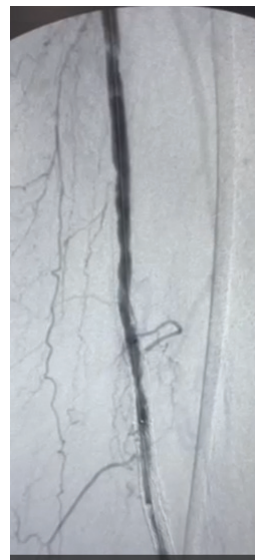

Post iCHOR



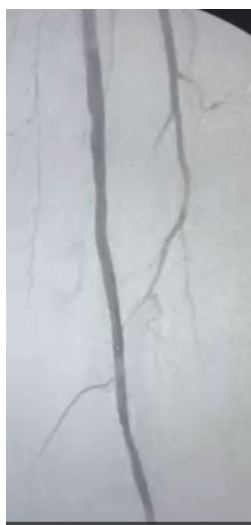

Post PTA



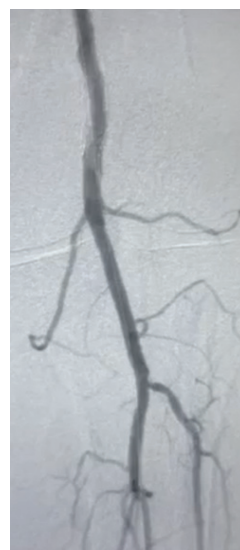

Final

* Time includes: device opened, clot sweep, flow restored, treatment of underlying lesion, closure.